

Figure 1

Figure 2

RAMS - [Lapointe, Mark W - 5551212. 10/06/2000 00:00]																																							
File Edit Exam Personnel Tools Window Help New Save Print Logout <input checked="" type="checkbox"/> Exams <input type="checkbox"/> Edit Exams																																							
Patient <input type="checkbox"/> Exam Detail <input type="checkbox"/> Patient Detail <input type="checkbox"/> CDS Codes																																							
Select an exam from the list to assign procedures to the exam from the list below.																																							
<table border="1"> <tr> <td>CT Scan</td> <td><input checked="" type="checkbox"/> 38</td> </tr> <tr> <td>Mammogram</td> <td><input type="checkbox"/></td> </tr> <tr> <td>MRI</td> <td><input type="checkbox"/></td> </tr> <tr> <td>Nuclear Med</td> <td><input type="checkbox"/></td> </tr> <tr> <td>Ultrasound</td> <td><input type="checkbox"/></td> </tr> <tr> <td>X-Ray</td> <td><input type="checkbox"/> 42</td> </tr> <tr> <td colspan="2"> Additional views: mammogram </td> </tr> <tr> <td colspan="2"> ABDOMEN FLAT AND UPRIGHT abdominal series </td> </tr> <tr> <td colspan="2"> Acromioclavicular Joint </td> </tr> <tr> <td colspan="2"> Additional views: mammogram </td> </tr> <tr> <td colspan="2"> AP Chest </td> </tr> <tr> <td colspan="2"> BA ENEMA </td> </tr> <tr> <td colspan="2"> BE W AIR CONTRAST </td> </tr> <tr> <td colspan="2"> Bilateral Ankles </td> </tr> <tr> <td colspan="2"> Bilateral Elbows </td> </tr> <tr> <td colspan="2"> Bilateral Feet </td> </tr> <tr> <td colspan="2"> Bilateral Femurs </td> </tr> <tr> <td colspan="2"> Bilateral Hands </td> </tr> <tr> <td colspan="2"> Bilateral Heels </td> </tr> </table>		CT Scan	<input checked="" type="checkbox"/> 38	Mammogram	<input type="checkbox"/>	MRI	<input type="checkbox"/>	Nuclear Med	<input type="checkbox"/>	Ultrasound	<input type="checkbox"/>	X-Ray	<input type="checkbox"/> 42	Additional views: mammogram		ABDOMEN FLAT AND UPRIGHT abdominal series		Acromioclavicular Joint		Additional views: mammogram		AP Chest		BA ENEMA		BE W AIR CONTRAST		Bilateral Ankles		Bilateral Elbows		Bilateral Feet		Bilateral Femurs		Bilateral Hands		Bilateral Heels	
CT Scan	<input checked="" type="checkbox"/> 38																																						
Mammogram	<input type="checkbox"/>																																						
MRI	<input type="checkbox"/>																																						
Nuclear Med	<input type="checkbox"/>																																						
Ultrasound	<input type="checkbox"/>																																						
X-Ray	<input type="checkbox"/> 42																																						
Additional views: mammogram																																							
ABDOMEN FLAT AND UPRIGHT abdominal series																																							
Acromioclavicular Joint																																							
Additional views: mammogram																																							
AP Chest																																							
BA ENEMA																																							
BE W AIR CONTRAST																																							
Bilateral Ankles																																							
Bilateral Elbows																																							
Bilateral Feet																																							
Bilateral Femurs																																							
Bilateral Hands																																							
Bilateral Heels																																							
Alford, Darrell Barnett, Edna Blackwell, Ella Carroll, Fay Deal, Donna Edwards, Sharon Gingras, Richard Kelly, Maida <input checked="" type="checkbox"/> 34 Lapointe, Mark W <input checked="" type="checkbox"/> 5551212.10/06/2000 00:00 Pearson, Larry																																							
Request No: 5551212 Req. By: ml Req. Location: Outpatient Refered By: Pressly, Jennings Dr <input checked="" type="checkbox"/> 36 Exam Date: 10/6/00 32 12:00:00 AM																																							
Read Date: 9/28/00 10/3/00 Clinical Notes: Stomach Pain																																							
Procedures: <input type="checkbox"/> abdominal series Status: Pending																																							
Date Requested: 9/26/00 10:41:13 AM Status Modified: 9/26/00 10:59:49 AM																																							
46																																							
Mark Lapointe																																							
10/6/00 INS																																							
Version 2.12																																							

Figure 3

15551212 10/06/2000 00:00

File Edit Exam Personnel Tools Window Help

New Save Print Log Out Close Exam Edit Exams

UnRead Exam View Edit Orientation Images CD

One Touch Reporting

Send

Alford, Darrell
Barnett, Edna
Blackwell, Ella
Carroll, Fay
Deal, Donna
Edwards, Shareon
Gingras, Richard
Kelly, Maida
Lapointe, Mark W

15551212 10/06/2000 00:00

Patient Name: Pearson, Larry

ABDOMINAL SERIES: Abdominal series examination demonstrates clear lung fields. The bowel gas pattern is unremarkable with normal definition of the psoas margins. Flank stripes appear well defined. Bony structures are intact as visualized. No evidence of free air accumulation or abnormal bowel gas collection is detected.

Impression: Abdominal series within normal limits.

54

58

40

44

Images File Orientation

Procedures Status

abdominal series Pending

Mark W

Figure 4

Figure 5

RAMS - ILapointe, Mark W - 5551212. 10/06/2000 00:00	
<input type="button" value="New"/> <input type="button" value="Edit"/> <input type="button" value="Delete"/> <input type="button" value="Personnel"/> <input type="button" value="Tools"/> <input type="button" value="Window"/> <input type="button" value="Help"/>	<input type="button" value="Save"/> <input type="button" value="Find"/> <input type="button" value="Logout"/> <input type="button" value="Close"/> <input type="button" value="Exams"/> <input type="button" value="Edit Exams"/> <input type="button" value="C2"/>
<input type="button" value="UnRead"/> <input type="button" value="Exam View"/> <input type="button" value="C1"/> <input type="button" value="Edit View"/> <input type="button" value="Logout"/> <input type="button" value="Zoom"/> <input type="button" value="C2"/> <input type="button" value="Images"/> <input type="button" value="CD"/>	<input type="button" value="More>>"/> <input type="button" value="One Touch Reporting"/> <input type="button" value="Send"/>
<p>ABDOMINAL SERIES:Abdominal series examination demonstrates clear lung fields. The bowel gas pattern is unremarkable with normal definition of the psoas margins. Flank stripes appear well defined. Bony structures are intact as visualized. No evidence of free air accumulation or abnormal bowel gas collection is detected.</p> <p>Impression: Abdominal series within normal limits.</p> <p>168</p>	
<p>Alford, Darrell Barnett, Edna Blackwell, Ella Carroll, Fay Deal, Donna Edwards, Shareon Gingras, Richard Kelly, Maida Lapointe, Mark W / 34 Pearson, Larry</p> <p>5551212 100620000000</p>	
<input type="checkbox"/> Procedures <input type="checkbox"/> abdominal series	<input type="checkbox"/> Status Pending
<input type="checkbox"/> Date Requested 9/26/00 10:41:13 AM	
<input type="checkbox"/> Status Modified 9/26/00 10:59:49 AM	
<input type="checkbox"/> Mark as Done	

Figure 6
44

RAMS - [Edit Tree]

File Edit Exam Person Tools Window Help

New Save Print Log Out Close Exams Edit Exams

Abdomen

84

Normal Abdominal series

Small bowel obstruction

Partial bowel obstruction

Probable ileus

Abdominal Ultrasound

Abdominal CT

Abdominal CT Scan

Chest

Cranial CT

Extremity CT

Gastrointestinal

Genitourinary

Head and Neck

Interventional and Vascular

Lower Extremity

Mammograms

MRI

Nuclear Medicine

Spine

Spine CT

Ultrasound

Upper Extremity

Operative Fluoroscopy

Procedures \ Notes

86

Add New

Detail

ABDOMINAL SERIES: Abdominal series examination demonstrates clear lung fields. The bowel gas pattern is unremarkable with normal definition of the psoas margins. Flank stripes appear well defined. Bony structures are intact as visualized. No evidence of free air accumulation or abnormal bowel gas collection is detected.

87

Node Catch

63

Impression: Abdominal series within normal limits.

81

NS

CAP

10/6/00

Visitor 2112

Mark LaPointe

Figure 7

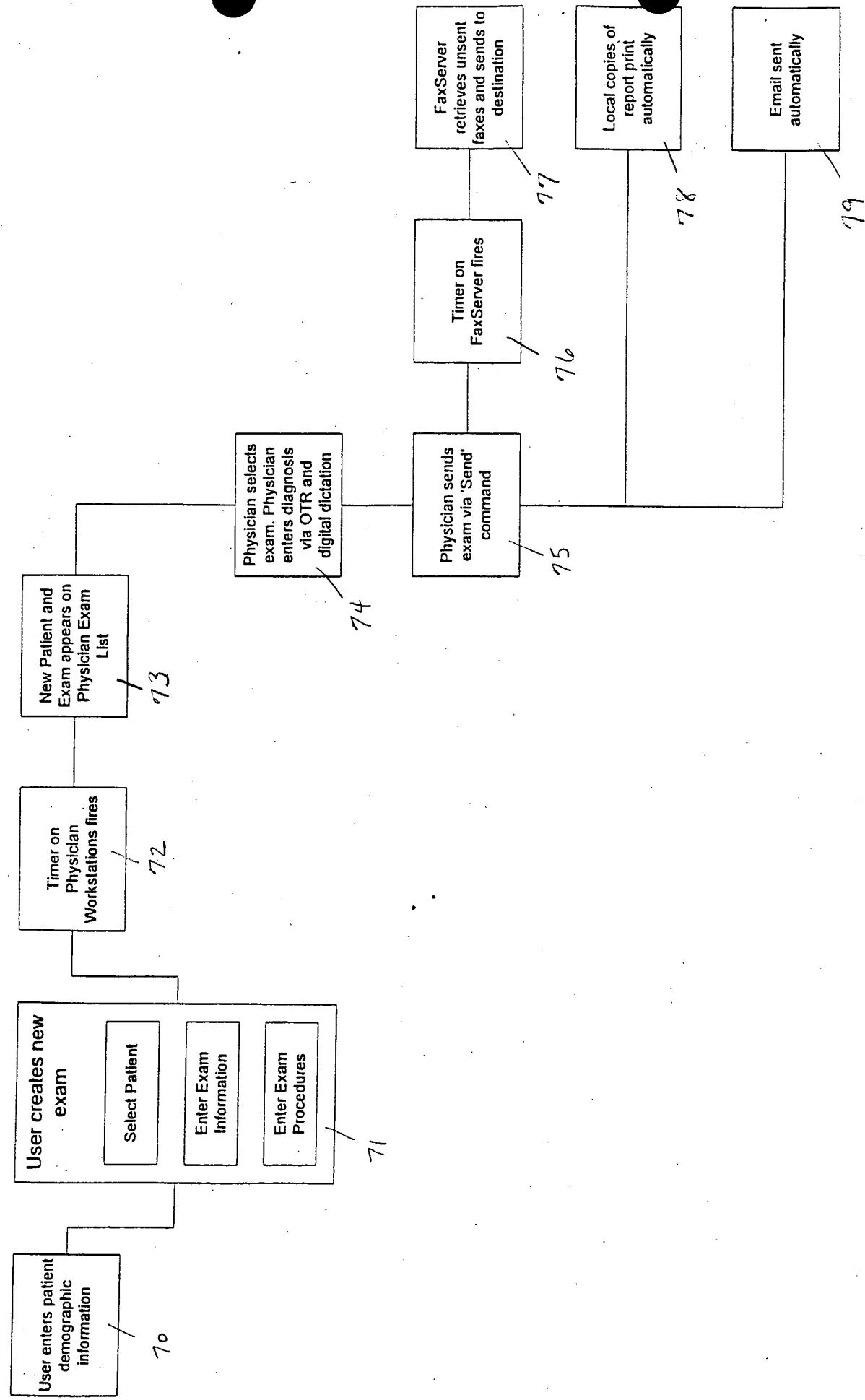

Figure 8